# BRAIN

A JOURNAL OF NEUROLOGY



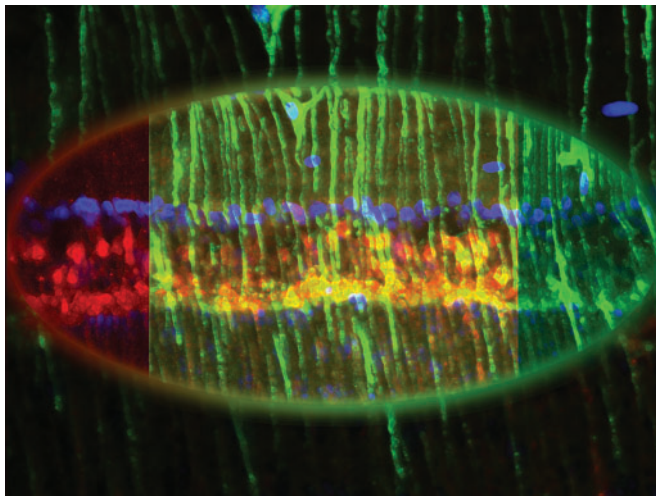

Retina subjected to inflammatory stimulation. Retinal astrocytes and Müller cells (green) upregulate ciliary neurotrophic factor expression (red). Dapi staining (blue) indicates nuclei. From Müller et al. Astrocyte-derived CNTF switches mature RGCs to a regenerative state following inflammatory stimulation. pp. 3308–3320.

## Contents

### Editorial

3055

### From The Archives

D. A. S. Compston

3057

### Scientific Commentary

**Cerebral vasoconstriction, headache and sometimes stroke: one syndrome or many?**

J. van Gijn

3060

### Review Articles

**Hypothermia in animal models of acute ischaemic stroke: a systematic review and meta-analysis**

H. B. van der Worp, E. S. Sena, G. A. Donnan, D. W. Howells and M. R. Macleod

3063

**Anosognosia for hemiplegia after stroke is a multifaceted phenomenon: a systematic review of the literature**

M. D. Orfei, R. G. Robinson, G. P. Prigatano, S. Starkstein, N. Rüsç, P. Bria, C. Caltagirone and G. Spalletta

3075

### Original Articles

**The clinical and radiological spectrum of reversible cerebral vasoconstriction syndrome. A prospective series of 67 patients**

A. Ducros, M. Boukobza, R. Porcher, M. Sarov, D. Valade and M.-G. Bousser

3091

**Association between cortical metabolite levels and clinical manifestations of migrainous aura: an MR-spectroscopy study**

U. G. Schulz, A. M. Blamire, R. G. Corkill, P. Davies, P. Styles and P. M. Rothwell

3102

**Oxidative and endoplasmic reticulum stress interplay in sporadic amyotrophic lateral sclerosis**

E. V. Ilieva, V. Ayala, M. Jové, E. Dalfó, D. Cacabelos, M. Povedano, M. J. Bellmunt, I. Ferrer, R. Pamplona and M. Portero-Otín

3111

**Multiparametric MRI evaluation of kainic acid-induced neuronal activation in rat hippocampus**

Y.-H. Hsu, W.-T. Lee and C. Chang

3124

**The frequency, complications and aetiology of ADHD in new onset paediatric epilepsy**

B. Hermann, J. Jones, K. Dabbs, C. A. Allen, R. Sheth, J. Fine, A. McMillan and M. Seidenberg

**3135**

**Distinct regional atrophy in the corpus callosum of patients with temporal lobe epilepsy**

B. Weber, E. Luders, J. Faber, S. Richter, C. M. Quesada, H. Urbach, P. M. Thompson, A. W. Toga, C. E. Elger and C. Helmstaedter

**3149**

**Quantitative diffusion MRI of hippocampus as a surrogate marker for post-traumatic epileptogenesis**

I. Kharatishvili, R. Immonen, O. Gröhn and A. Pitkänen

**3155**

**Stereoelectroencephalography in presurgical assessment of MRI-negative epilepsy**

A. McGonigal, F. Bartolomei, J. Régis, M. Guye, M. Gavaret, A. T.-D. Fonseca, H. Dufour, D. Figarella-Branger, N. Girard, J.-C. Péragut and P. Chauvel

**3169**

**Autobiographical memory after temporal lobe resection: neuropsychological and MRI volumetric findings**

M. Noulhiane, P. Piolino, D. Hasboun, S. Clemenceau, M. Baulac and S. Samson

**3184**

**Impaired tuning of a fast occipito-temporal response for print in dyslexic children learning to read**

U. Maurer, S. Brem, K. Bucher, F. Kranz, R. Benz, H.-C. Steinhausen and D. Brandeis

**3200**

**A non-spatial bias favouring fixated stimuli revealed in patients with spatial neglect**

R. Ptak, A. Schnider, L. Golay and R. Müri

**3211**

**Neurocognitive endophenotypes of obsessive-compulsive disorder**

L. Menzies, S. Achard, S. R. Chamberlain, N. Fineberg, C.-H. Chen, N. del Campo, B. J. Sahakian, T. W. Robbins and E. Bullmore

**3223**

**Analysis of the UK diagnostic strategy for limb girdle muscular dystrophy 2A**

E. J. Groen, R. Charlton, R. Barresi, L. V. Anderson, M. Eagle, J. Hudson, M. S. Koref, V. Straub and K. M. D. Bushby

**3237**

**Clinical and morphological phenotype of the filamin myopathy: a study of 31 German patients**

R. A. Kley, Y. Hellenbroich, P. F. M. van der Ven, D. O. Fürst, A. Huebner, V. Bruchertseifer, S. A. Peters, C. M. Heyer, J. Kirschner, R. Schröder, D. Fischer, K. Müller, K. Tolksdorf, K. Eger, A. Germing, T. Brodherr, C. Reum, M. C. Walter, H. Lochmüller, U.-P. Ketelsen and M. Vorgerd

**3250**

**Chloride channel myotonia: exon 8 hot-spot for dominant-negative interactions**

D. Fialho, S. Schorge, U. Pucovska, N. P. Davies, R. Labrum, A. Haworth, E. Stanley, R. Sud, W. Wakeling, M. B. Davis, D. M. Kullmann and M. G. Hanna

**3265**

**Mechanisms underlying intranuclear rod formation**

A. Domazetovska, B. Ilkovski, S. T. Cooper, M. Ghodussi, E. C. Hardeman, L. S. Minamide, P. W. Gunning, J. R. Bamburg and K. N. North

**3275**

**McLeod myopathy revisited: more neurogenic and less benign**

E. Hewer, A. Danek, B. G. Schoser, M. Miranda, R. Reichard, C. Castiglioni, M. Oechsner, H. H. Goebel, F. L. Heppner and H. H. Jung

**3285**

**Neuropathological changes in essential tremor: 33 cases compared with 21 controls**

E. D. Louis, P. L. Faust, J.-P. G. Vonsattel, L. S. Honig, Alex Rajput, C. A. Robinson, Ali Rajput, R. Pahwa, K. E. Lyons, G. W. Ross, S. Borden, C. B. Moskowitz, A. Lawton and N. Hernandez

**3297**

**Astrocyte-derived CNTF switches mature RGCs to a regenerative state following inflammatory stimulation**

A. Müller, T. G. Hauk and D. Fischer

**3308**

**Mature astrocytes in the adult human neocortex express the early neuronal marker doublecortin**

R. W. H. Verwer, A. A. Sluiter, R. A. Balesar, J. C. Baayen, D. P. Noske, C. M. F. Dirven, J. Wouda, A. M. van Dam, P. J. Lucassen and D. F. Swaab

**3321**

**Serum GFAP is a diagnostic marker for glioblastoma multiforme**

C. S. Jung, C. Foerch, A. Schänzer, A. Heck, K. H. Plate, V. Seifert, H. Steinmetz, A. Raabe and M. Sitzer

**3336**

**Book Review**

**Fashion and cult in neuroscience—the case of hysteria**

S. Shorvon

**3342**

**Letters to the Editor**

**Hyperglycaemia and the outcome of stroke**

A. J. Metso and K. Murros

**e85**

**Reply: Hyperglycaemia and the outcome of stroke**

M. Uyttenboogaart, M. W. Koch, P. C. Vroomen, G.-J. Luijckx and J. De Keyser

**e86**